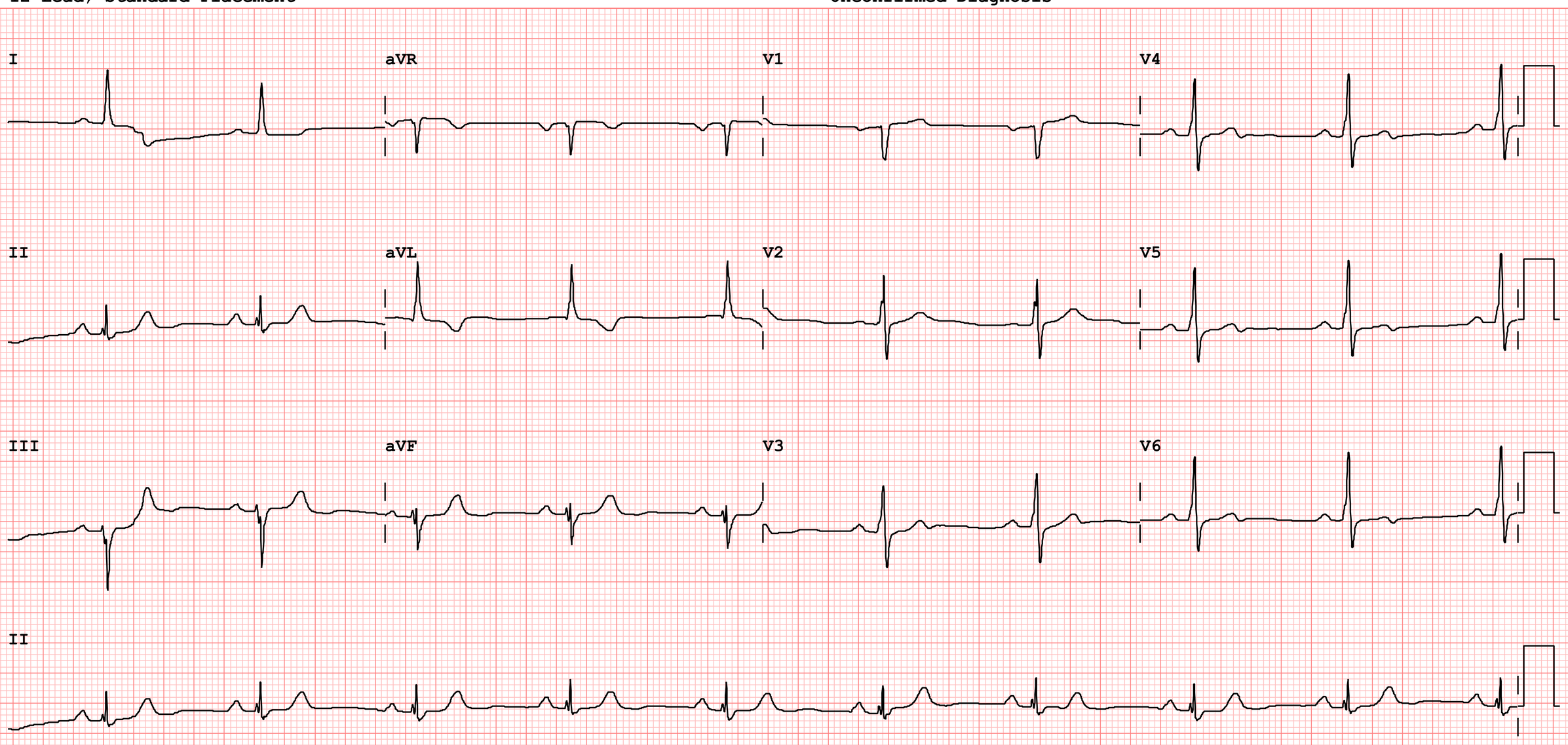
PANNATI MOGILI 16/04/2021 13:41:24

65 Years Male SRINIVASA HEART CENTRE,HNK,WGL.

Rate	58	. SINUS RHYTHM	normal P axis, V-rate 50- 99
RR	1034	. CONSIDER LEFT ATRIAL ENLARGEMENT	wide or notched P waves
PR	176	. BORDERLINE LEFT AXIS DEVIATION	QRS axis (-15,-29)
QRSD	108	. ABNORMAL R-WAVE PROGRESSION, EARLY TRANSITION	QRS area>0 in V2
QT	381	. ABNORMAL T, CONSIDER ISCHEMIA, LATERAL LEADS	T <-0.20mV, I aVL V5 V6
QTcB	375	. BASELINE WANDER IN LEAD(S) V3,V4,V5	
QTcF	377		
--AXIS--			
P	52		
QRS	-22		
T	103		

- ABNORMAL ECG -

12 Lead; Standard Placement Unconfirmed Diagnosis



Device: Speed: 25 mm/sec Limb: 10 mm/mV Chest: 10.0 mm/mV F 60~ 0.15-150 Hz 100B CL P?